

J-GIRON – P -FAJADET

F, 32 ans

Longue histoire de « granulomatose »
médiastino pulmonaire agressive

Crachats hémoptoïques récents
minimes mais répétés....

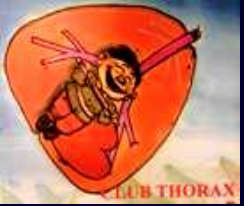

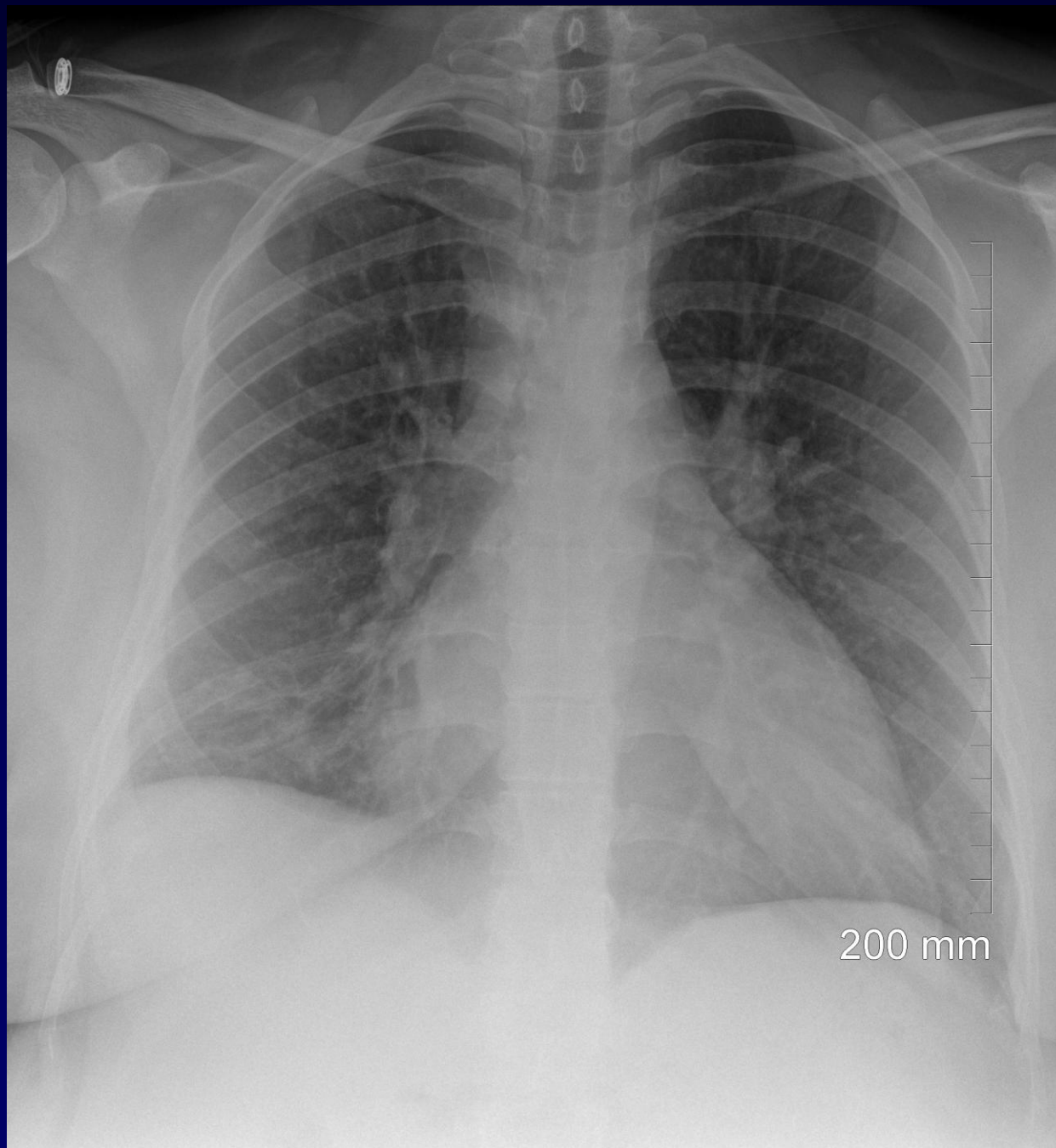

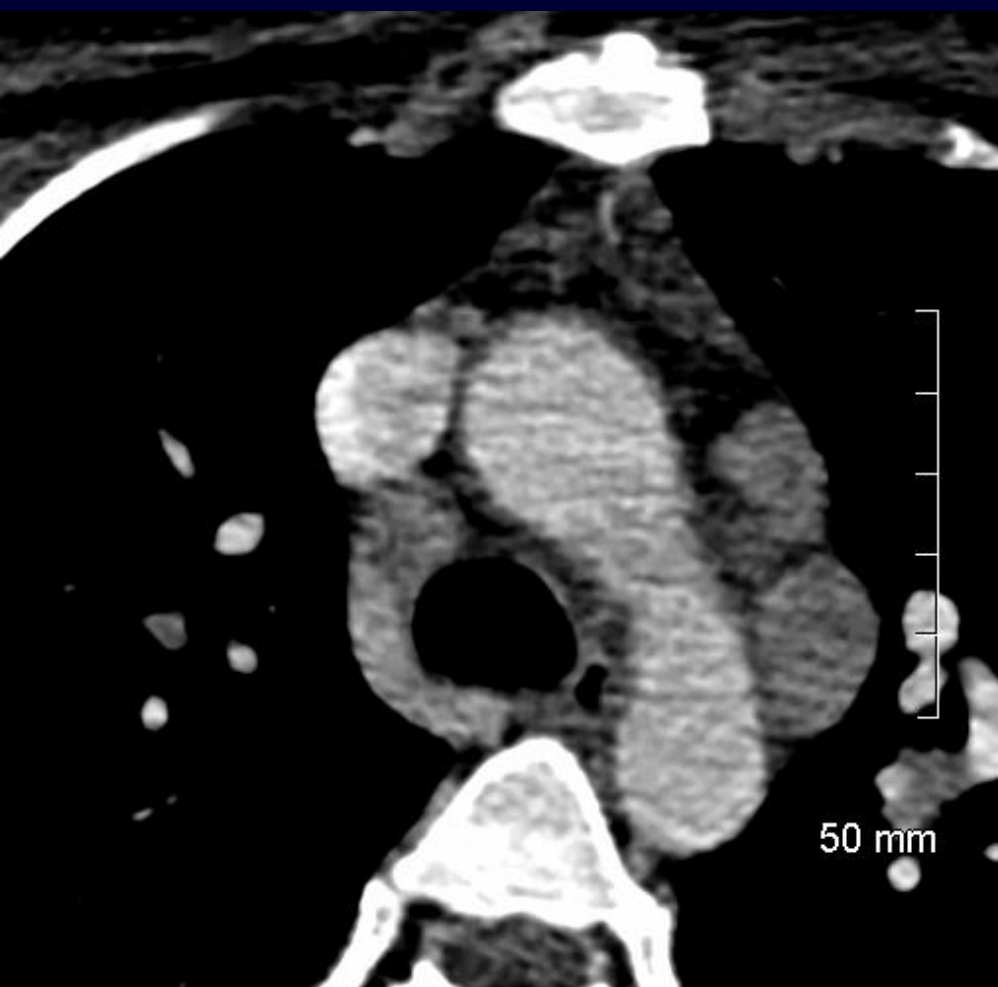

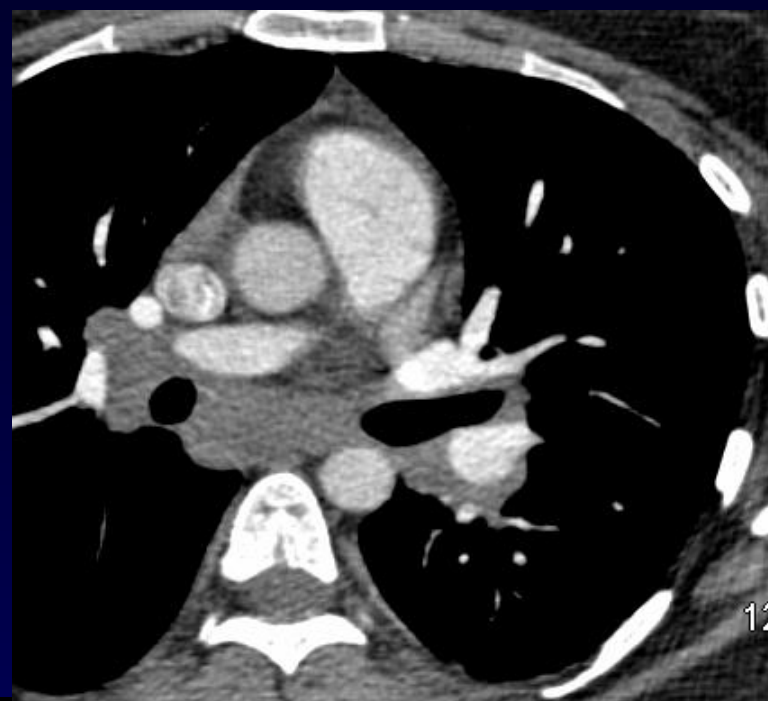

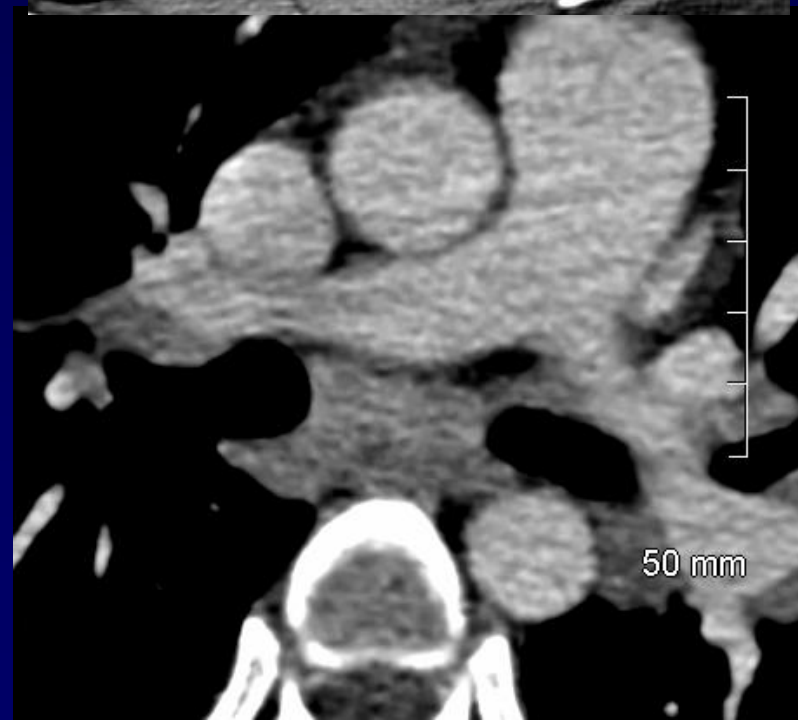

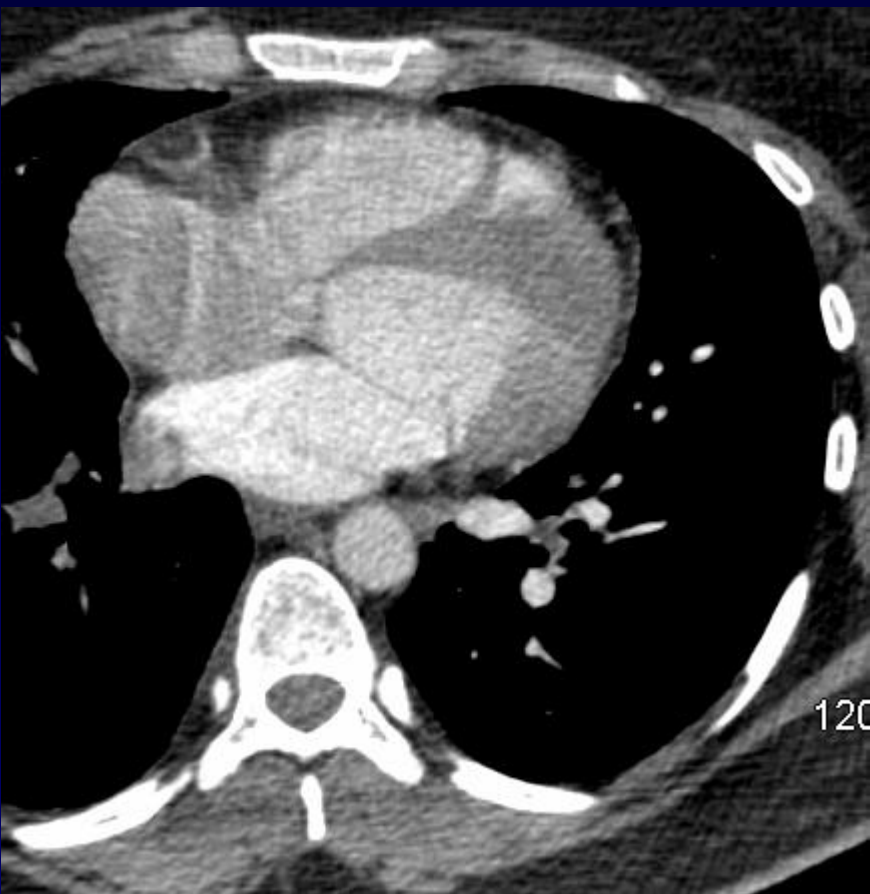

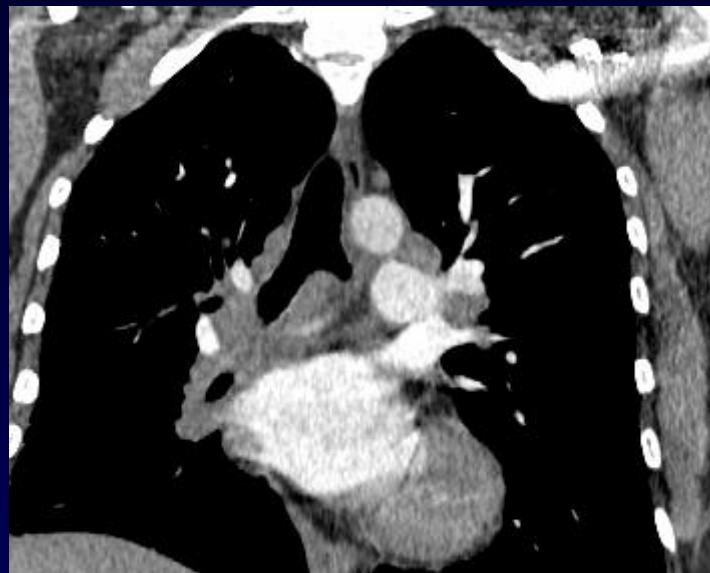

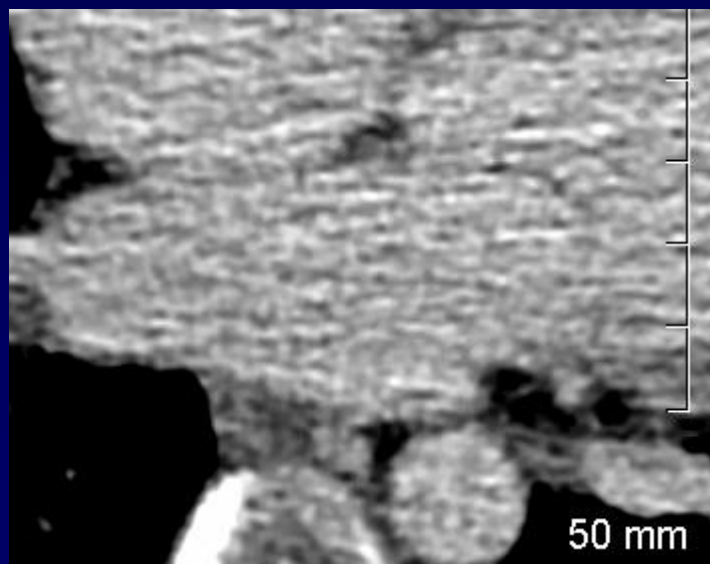

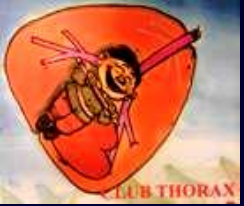

TEP





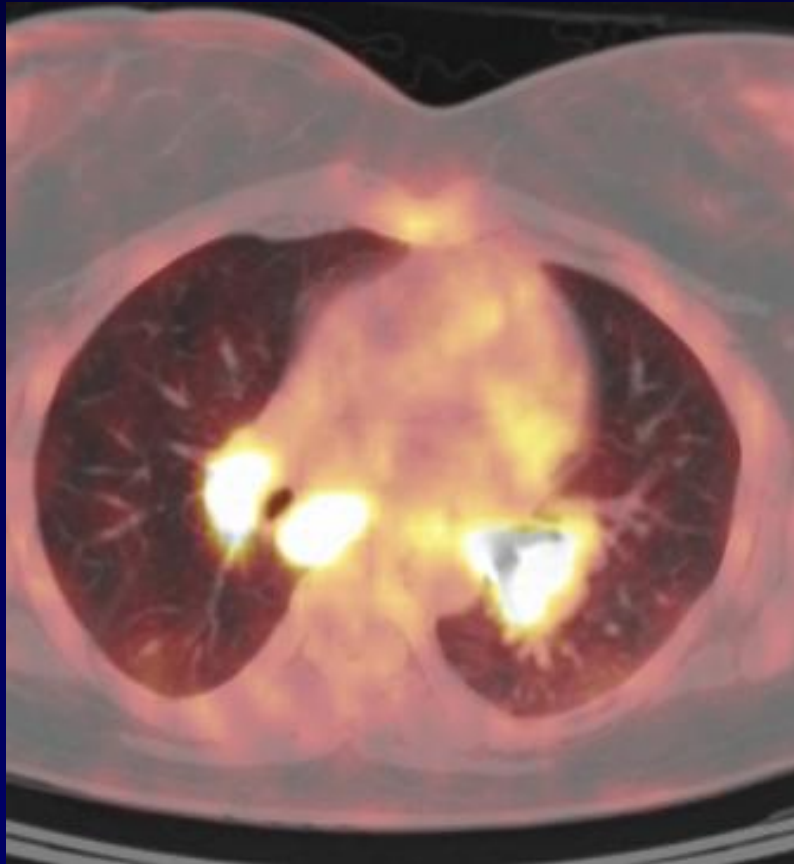

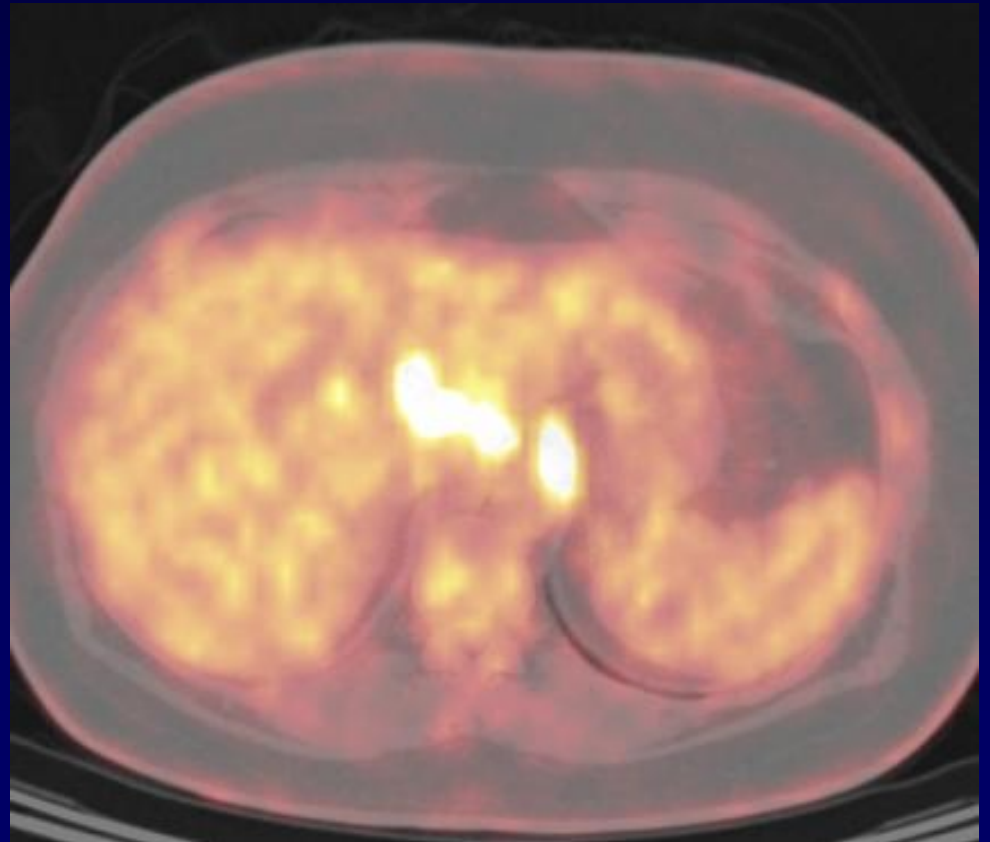

Diagnostic ?



DIAGNOSTIC:

Granulomatose (Sarcoïdose ?)

Agressive

Atteinte veine pulmonaire inf D

AVENIR ?

.... maladie veino –occlusive grave

...Lobectomie de nécessité ?